Cardiology and Angiology: An International Journal



7(3): 1-5, 2018; Article no.CA.40489 ISSN: 2347-520X, NLM ID: 101658392

Double Outlet Right Ventricle with Dextrocardia and Situs Inversus in a Three-Year-Old Boy: A Case Report and Review of Literature

Rose O. Abah^{1,2*}, Adegboyoga O. Shogo² and Martha O. Ochoga^{1,2}

¹Department of Paediatrics, College of Health Sciences, Benue State University, Makurdi, Nigeria. ²Department of Paediatrics, Benue State University Teaching Hospital, Makurdi, Nigeria.

Authors' contributions

This work was carried out in collaboration between all authors. Author ROA developed the concept, defined the intellectual content and did part of the literature search while author AOS was involved with the data acquisition and initial manuscript preparation. Author MOO contributed to the development of the intellectual concept and editing of the manuscript. All the authors reviewed and approved the final draft of the manuscript.

Article Information

DOI: 10.9734/CA/2018/40489 <u>Editor(s):</u> (1) Francesco Pelliccia, Professor, Department of Heart and Great Vessels, University La Sapienza, Rome, Italy. <u>Reviewers:</u> (1) Doaa Mohamed El Amrousy, Tanta University, Egypt. (2) Severin Emilia, Carol Davila University of Medicine and Pharmacy, Romania. Complete Peer review History: <u>http://www.sciencedomain.org/review-history/23977</u>

Case Report

Received 24th January 2018 Accepted 30th March 2018 Published 4th April 2018

ABSTRACT

Aims: To highlight the rare occurrence of double outlet right ventricle (DORV) with Dextrocardia and Situs Inversus in a three-year-old boy viz-a-viz what has been reported in the literatures. **Presentation of Case:** N.A is a three year old boy who presented with easy fatiguebility, bluish discolouration of lips and tongue and occasional dyspnoea on exertion noticed since about 12 months of life. There was no associated history of cough, leg swelling or frequent hospitalization. Physical examination revealed a small for age, centrally cyanosed boy with conjuctival ejection, and grade 4 digital clubbing. Pulse rate was 100 beats /min regular and synchronous with other peripheral pulses. There was a praecordial bulge to the right with apex beat at the 4th right intercostal space mid-clavicular line. Heart sounds were 1st and 2nd with a grade 2 systolic murmur at the right upper sternal border. The liver was 4 cm palpable below the left costal margin firm non-tender. Pulse oximetry showed SPO2 value of 75-79% in ambient air. He had chest radiograph, electrocardiogram, abdominal ultrasound and two-dimensional echocardiography which confirmed a

diagnosis of DORV with Situs totalis.

Discussion and Conclusion: Situs Inversus totalis (Dextrocardia co-existing with Situs inversus) is associated with lower incidence of congenital heart defects as compared with Dextrocardia and Situs solitus. The defects commonly associated with it, are a transposition of great arteries (TGA) and ventricular septal defects (VSD) unlike in the index patient where DORV is being reported.

Keywords: Congenital; dextrocardia; double outlet right ventricle; situs inversus.

1. INTRODUCTION

Double Outlet Right Ventricle (DORV) is a cyanotic congenital heart disease in which both the aorta and pulmonary artery arises from the right ventricle with a ventricular septal defect (VSD) being the only outlet from the left ventricle [1]. It represents <1% of all congenital heart defects.

Dextrocardia is an abnormal congenital positioning of the heart in which the heart lies in the right side of the chest as against its natural position on the left. Situs inversus is a condition in which the primary visceral organs are mirrored from their standard positions, that is the left morphological atrium is on the right while the morphological right atrium, the liver and gallbladder are on the left [2].

Situs inversus with dextrocardia is also termed situs inversus totalis because the cardiac position, as well as the atrial chambers and abdominal viscera, is a mirror image of the normal anatomy [3]. It is a rare condition with prevalence put at 1 in 10,000 in some population [5]. It is generally asymptomatic except when associated with congenital heart defects – commonly transposition of great vessels - which is seen in 5 to 10% of cases [4].

The case presented below is that of a 3 yr old boy with double outlet right ventricle, dextrocardia and situs inversus.

2. PRESENTATION OF CASE

N.A is a 3 year old Nigerian male child who presented at the paediatric outpatient clinic of our health facility with complaints of easy fatigueability noticed since 12 months of life. There was history of bluish discolouration of lips and tongue as well as occasional dyspnea on exertion but with no history of cough, body swellings or frequent hospitalizations. He is the third of 3 children and a product of term gestation delivered via caesarean section on account of antepartum haemorrhage. There was no history of exanthematous febrile illness or exposure to radiation in mother during pregnancy. Mother, however, had ingestion of herbal medications throughout pregnancy. There were no adverse events during the neonatal period. He had no feeding difficulties and was said to be otherwise well until onset of symptoms. There is no history suggestive of Consanguinity between the parents.

On examination, he was centrally cyanosed (SPO₂ of 75 - 79% in room air), had conjuctival ejection, grade 4 digital clubbing with no obvious dysmorphic features or pedal oedema. His weight was 11 kg and height was 80 cm, both are less than the 3rd percentile for age using the 2007 WHO growth chart. His peripheral pulses were regular and synchronous with a rate of 100 bpm, full volume. There was precordial bulge to the right and cardiac apical impulse was located in the fourth right intercostal space. His heart sounds were 1st and 2nd with a grade 2/6 systolic murmur at the upper right sternal border. He had a palpably enlarged liver which was 4 cm (span of 10 cm) below the left costal margin, firm and non-tender.

His haematocrit ranges between 60.9-70.1% (Hb:18.2-22.4 g/dl). Chest radiograph showed cardiac apex in the right hemithorax with oligaemic lung fields and stomach gas shadow on the right. Abdominal ultrasound scan demonstrated reversed anatomy with the liver on the left while the spleen was on the right. A 2D echocardiogram done revealed a double outlet right ventricle (DORV) with tetralogy of Fallot (TOF) physiology.

A diagnosis of DORV with Dextrocardia and Situs inversus was made and parents were counselled on the nature of the disease and available treatment options. Parents are financially incapacitated hence, for now no plan for surgical intervention but patient is on followup.

3. DISCUSSION

DORV has four sub-divisions based on the position of the VSD and absence or

presence of a pulmonary stenosis. They include DORV with subaortic VSD (55%-70%) of cases), DORV with subpulmonary VSD (10%-DORV 30% of cases). with doubly VSD (<5% committed of cases) and DORV with non-committed VSD (10% of cases) [3].

In the index patient, the echocardiographic finding was that of a large aorta overriding a large unrestrictive VSD, this describes the lesion in DORV with subaortic VSD. There was also an accompanying narrowing of the main pulmonary artery with a Peak gradient of 15 mmHg across the pulmonary valve (measures 0.73 cm), giving rise to the Tetralogy of Fallot physiology found in this patient.

DORV has been reported to co-exist with other congenital cardiac defects. Occurrence rates of associated cardiovascular anomalies include: pulmonary stenosis 21-47% (most commonly observed with subaortic type VSD), atrial septal defect 21-26%, patent ductus arteriosus 16%. atrioventricular canal 8%, subaortic stenosis 3coarctation/hypoplastic arch/interrupted 30%. aortic arch 2-45%, and mitral valve anomalies 30% [5].Our patient had the most commonly reported associated cardiovascular anomaly (pulmonary stenosis) alongside the most common form of DORV (subaortic type VSD).

There has been a previously reported case series of DORV with associated Ventricular septal defect(VSD), Pulmonary Stenosis (PS) and Atrial Septal Defect (ASD) [6] but nothing on DORV occurring with Situs inversus totalis as found in our patient to the best of our knowledge.

Clinical features of DORV depend on the variant. DORV with TOF physiology typically present with features of Tetralogy of Fallot such as hypoxic spells, cyanosis, digital clubbing and systolic murmur. All of which were present in our patient.

Dextrocardia is a congenital anomaly in which the base-to-apex axis of the heart points to the right at birth instead of the normal left direction. It was first recognized by Marco Severino in 1643 [3]. Dextrocardia is believed to occur in approximately 1 in 12,019 pregnancies [7]. A chest radiograph and ECG tracing are enough as a complement with clinical examination findings to diagnose Dextrocardia. The typical ECG findings are those of a predominantly negative P wave, QRS complex and T wave in Lead I. There could also be low voltages in $V_3 - V_6$ since these leads are normally placed on the left side of the chest. In the index patient, the ECG tracing showed a negative P wave & T wave in lead I as well as low voltage in leads V₃-V₆ which are inkeeping with Dextrocardia. The Chest radiograph also demonstrated the cardiac shadow oriented to the right. These investigation results are shown in Figs. 1 and 2. The exact cause of Dextrocardia is unknown but it has been linked to several factors including autosomal recessive with incomplete gene penetrance. maternal diabetes, cocaine use and conjoined twinning [8].

Situs inversus was described about a century after Dextrocardia. It was first recognised by Matthew Baillie as a congenital defect in which there is a complete mirror-image reversal of the thoracic and abdominal organs [3]. Dextrocardia occurring with situs inversus is referred to as situs inversus totalis. It is a rare condition with an incidence of 1 in 10,000 of the general population, no racial predilection, and a male-to-female ratio of 1:1 [9]. Situs inversus is believed to occur as a result of absence of a single protein, due to mutation on murine Chromosome 12, which is important in the regulation of correct handedness [10].

Patients with dextrocardia and Situs inversus are usually asymptomatic and discovered commonly during routine examination or while being evaluated for unrelated illness as documented in several literatures [9-13]. This is in contrast with our patient who came into notice with symptoms referable to the heart.

Situs inversus totalis is known to be associated with lower incidence of congenital cardiac disease (0-10%) as compared to dextrocardia with situs solitus[8]. The cardiac defects commonly found in association with Situs inversus totalis are Transposition of ventricular areat vessels and septal defects [14] as against DORV found in the index patient.

The recognition of Situs inversus totalis is important for preventing surgical mishaps that could occur from the failure to recognize reversed anatomy or an atypical history. For example, in a patient with situs inversus, cholecystitis typically causes left upper quadrant pain, and appendicitis a left lower quadrant pain.

Abah et al.; CA, 7(3): 1-5, 2018; Article no.CA.40489

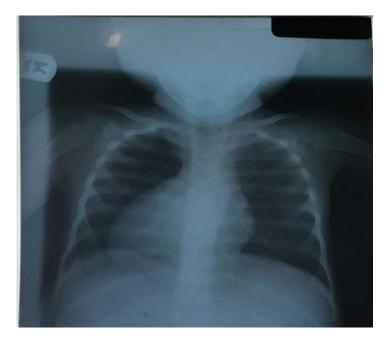

Fig. 1. Chest X-ray

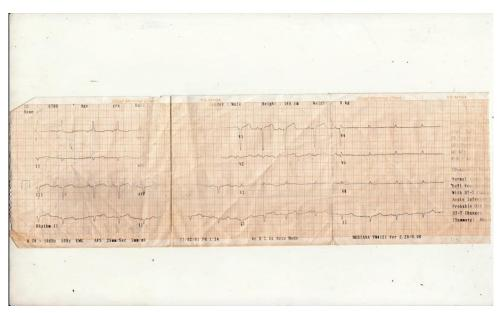

Fig. 2. ECG

4. CONCLUSION

This case highlights the rare occurrence of Double Outlet Right Ventricle with Situs Inversus Totalis which, to the best of our knowledge, has not been reported in Nigeria. This adds to the growing list of various possible cardiac anomalies that may co-exist with dextrocardia and situs inversus.

CONSENT

I wish to thank the patient, the caregiver who agreed for the report to be written and the doctors in the unit for detailed documentation.

ETHICALAPPROVAL

Approval was obtained from the health ethical committee of the Benue State University Teaching Hospital before writing the report.

COMPETING INTERESTS

Authors have declared that no competing interests exist.

REFERENCES

- Park MK, Troxler RG. Cyanotic congenital heart defects in: Paediatric cardiology for practitioners 4th ed. St. Louis: Mosby Inc. 2002; 231-235.
- 2. Capdevilla J, Belmonte JCI. Knowing left from right: The molecular basis of laterality defects. Molecular Medicine Today. 2000;6:112-118.
- Wilhelm A. Situs inversus imaging. In: Karani J (Chief Ed). eMedicine; Available:<u>http://emedicine.medscape.com/article/413679-overview</u>. (Accessed: June 28, 2017)
- Oppido G, Napoleone CP, Martano S, Gargiulo G. Hypoplastic left heart syndrome in Situs inversus totalis. Eur J Cardiothorac Surg. 2004;26:052-1054.
- Brown JW, Ruzmetov M, Okada Y. Surgical results in patients with double outlet right ventricle: A 20-year experience. Ann Thorac Surg 2001;72:1630-1635.
- Chinawa JM, Eze JC, Obu HA, Chukwu B. Double outlet right ventricle with anatomical associations of ventricular septal defect (VSD), pulmonary stenosis

(PS) and atrial septal defect (ASD) presenting as inoperable cardiac disease: Case series. Orient Journal of Medicine. 2013;25:62-66.

- Bohun CM, Potts JE, Casey BM, Sandor GG. A population-based study of cardiac malformations and outcomes associated with dextrocardia. Am. J. Cardiol. 2007; 100(2):305–309
- 8. Saleh AA. Dextrocardia with situs inversus in a boy: A case report. Int J Contemp Pediatr. 2016;3(3):1096-1098.
- Uchenna DI, Jesuorobo DE, Anyalechi JI. dextrocardia with situs inversus totalis in an adult Nigerian: A case report. American Journal of Medical Sciences and Medicine 2012;2(3):59-61.
- Sudhir T, Pratima K, Deepak K. Situs inversus with dextrocardia with complex congenital heart disease: A case report. Int. J Recent Trends Sci Tech. 2013;9(1):86-88.
- Isezuo SA, Ma'aji SM, Isah U, Makusidi A. Dextrocardia with situs viscerum inversus totalis in a 65 year old man: A case report. Nig Jour Clin Pract 2010;13(1):98-100.
- Ikram A, Anis I. Misdiagnosis of dextrocardia and situs inversus in a two year old female. Annals Abbasi Shaheed Hospital & Karachi Medical & Dental College. 2015;20(1):73-76.
- Garba BI, Adelakun MB, Aminu MS, Onazi SO, Musa A, Sule MB. Incidental finding of dextrocardia with situs inversus totalis in a day old neonate: Case report and review of the literature. Niger J Paed. 2014;41(3):251-253.
- 14. Radhika D, Rekha N, Mohan KVM. Dextrocardia with situs inversus –A case report. Int Jour Anat Variat. 2011;4:88-89.

© 2018 Abah et al.; This is an Open Access article distributed under the terms of the Creative Commons Attribution License (http://creativecommons.org/licenses/by/4.0), which permits unrestricted use, distribution, and reproduction in any medium, provided the original work is properly cited.

Peer-review history: The peer review history for this paper can be accessed here: http://www.sciencedomain.org/review-history/23977